**NEUROANATOMY**  
**Overview**  
**of the Cat Spinal Nerves**



**CAT  
SPINAL  
NERVES  
Brachial  
Plexus**



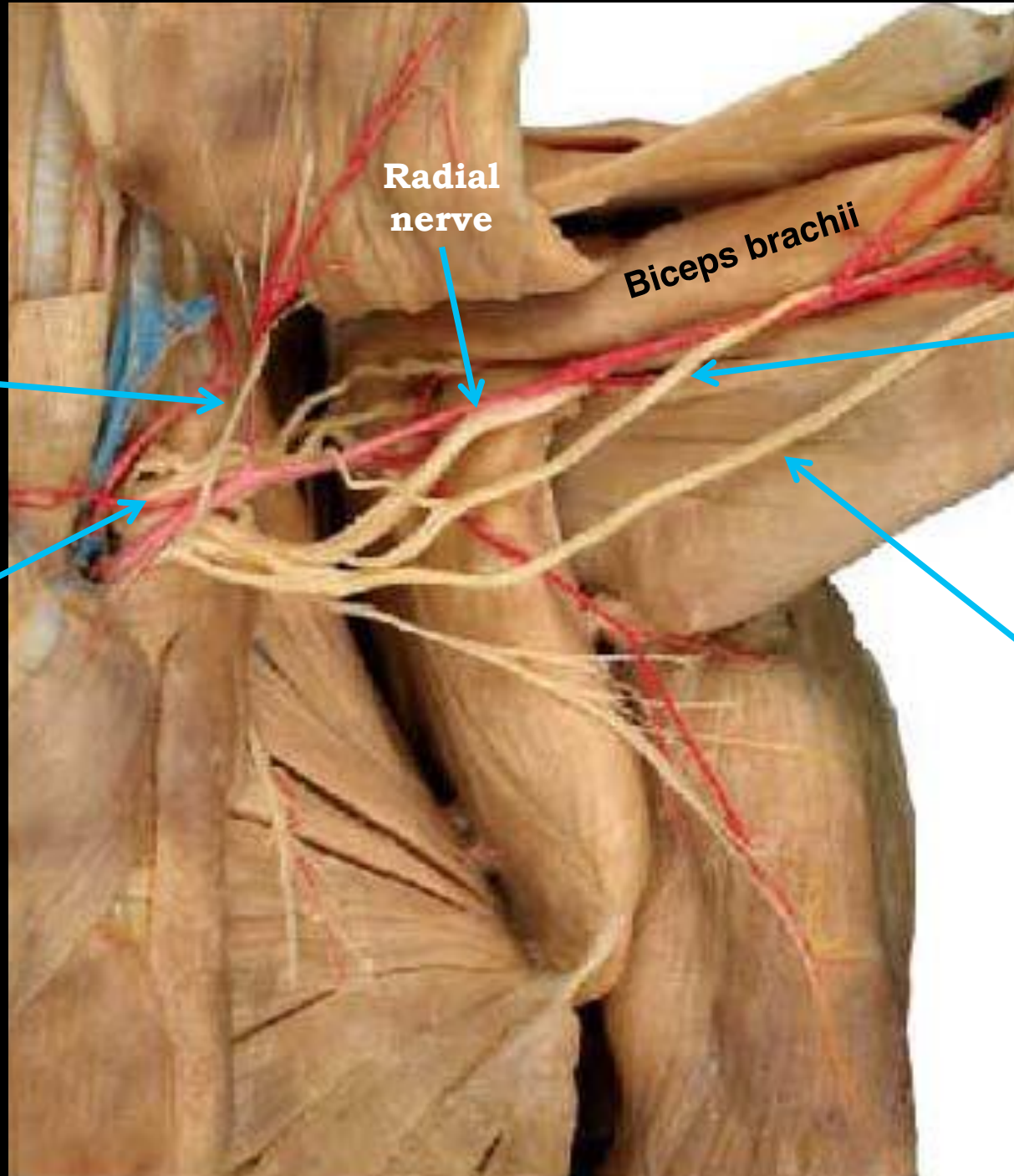

**Subscapular  
nerve**

**Radial  
nerve**

**Biceps brachii**

**Median  
nerve**

**Axillary  
nerve**

**Ulnar  
nerve**



**Subscapular  
nerve**

**Axillary  
nerve**

**Radial  
nerve**

**Biceps brachii**

**CAT  
SPINAL  
NERVES  
Brachial  
Plexus**

**Median  
nerve**

**Ulnar  
nerve**







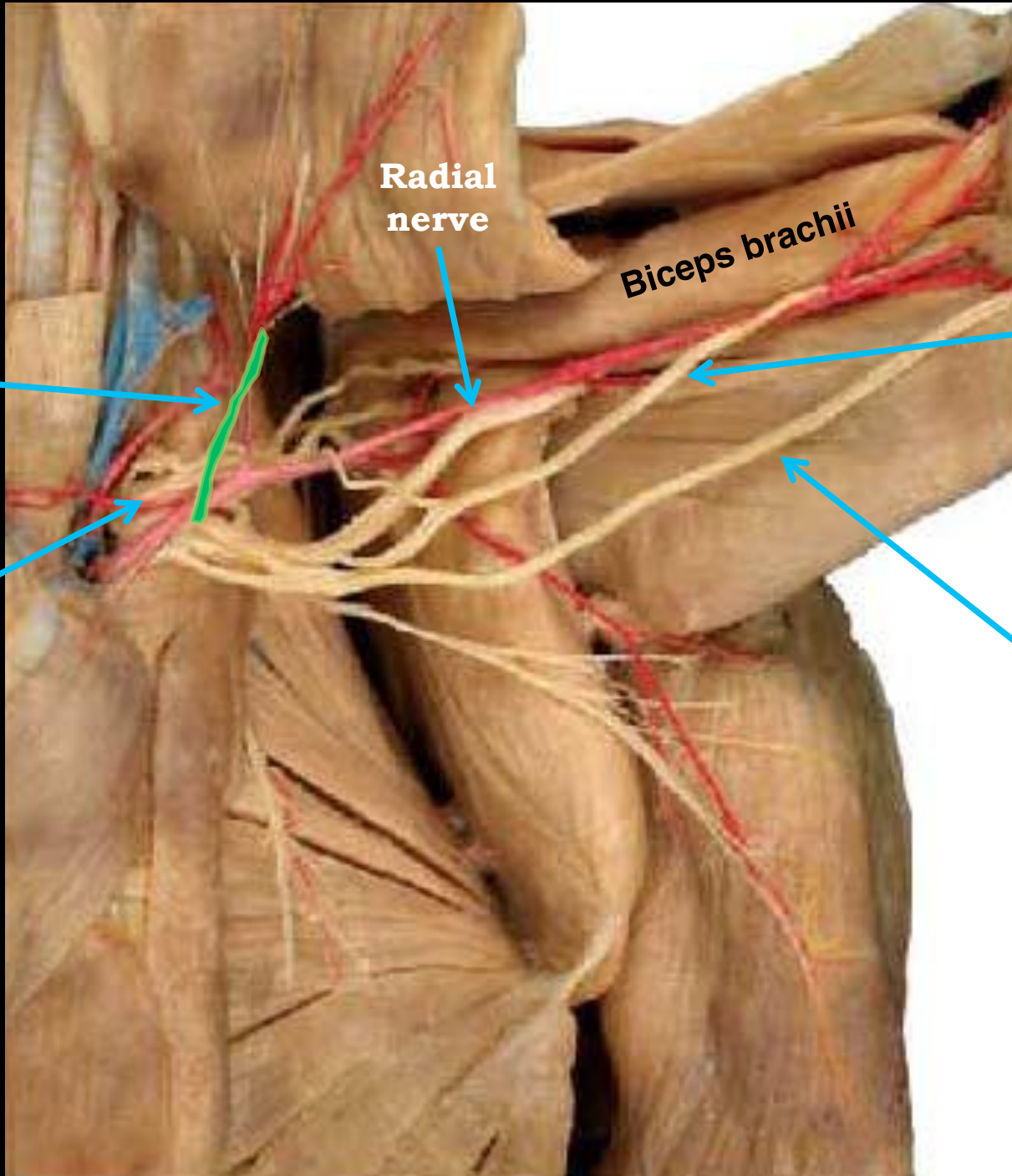

**CAT  
SPINAL  
NERVES  
Brachial  
Plexus**

**Subscapular  
nerve**

**Radial  
nerve**

**Biceps brachii**

**Median  
nerve**

**Axillary  
nerve**

**Ulnar  
nerve**





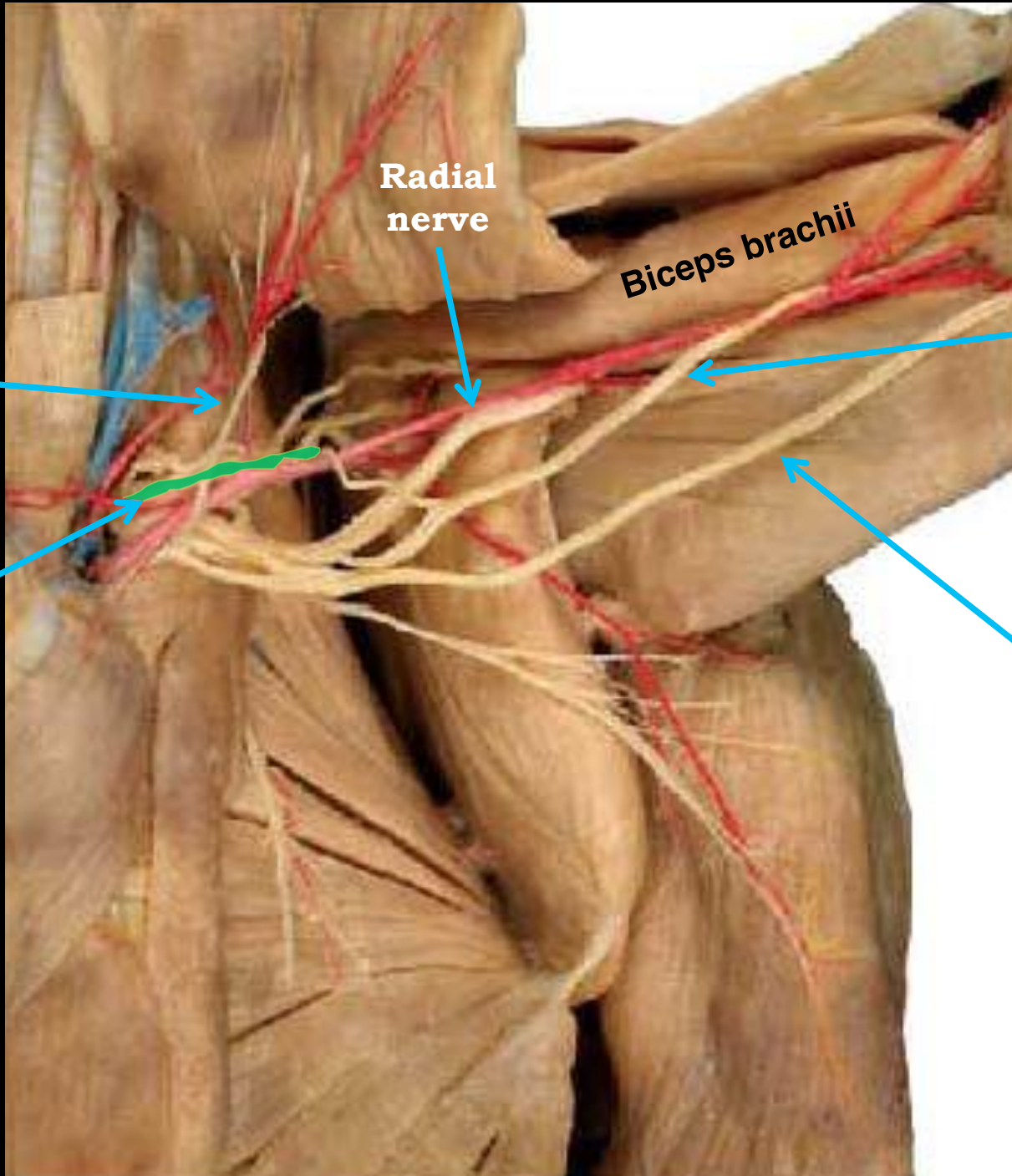

**CAT  
SPINAL  
NERVES  
Brachial  
Plexus**

**Subscapular  
nerve**

**Radial  
nerve**

**Biceps brachii**

**Median  
nerve**

**Axillary  
nerve**

**Ulnar  
nerve**







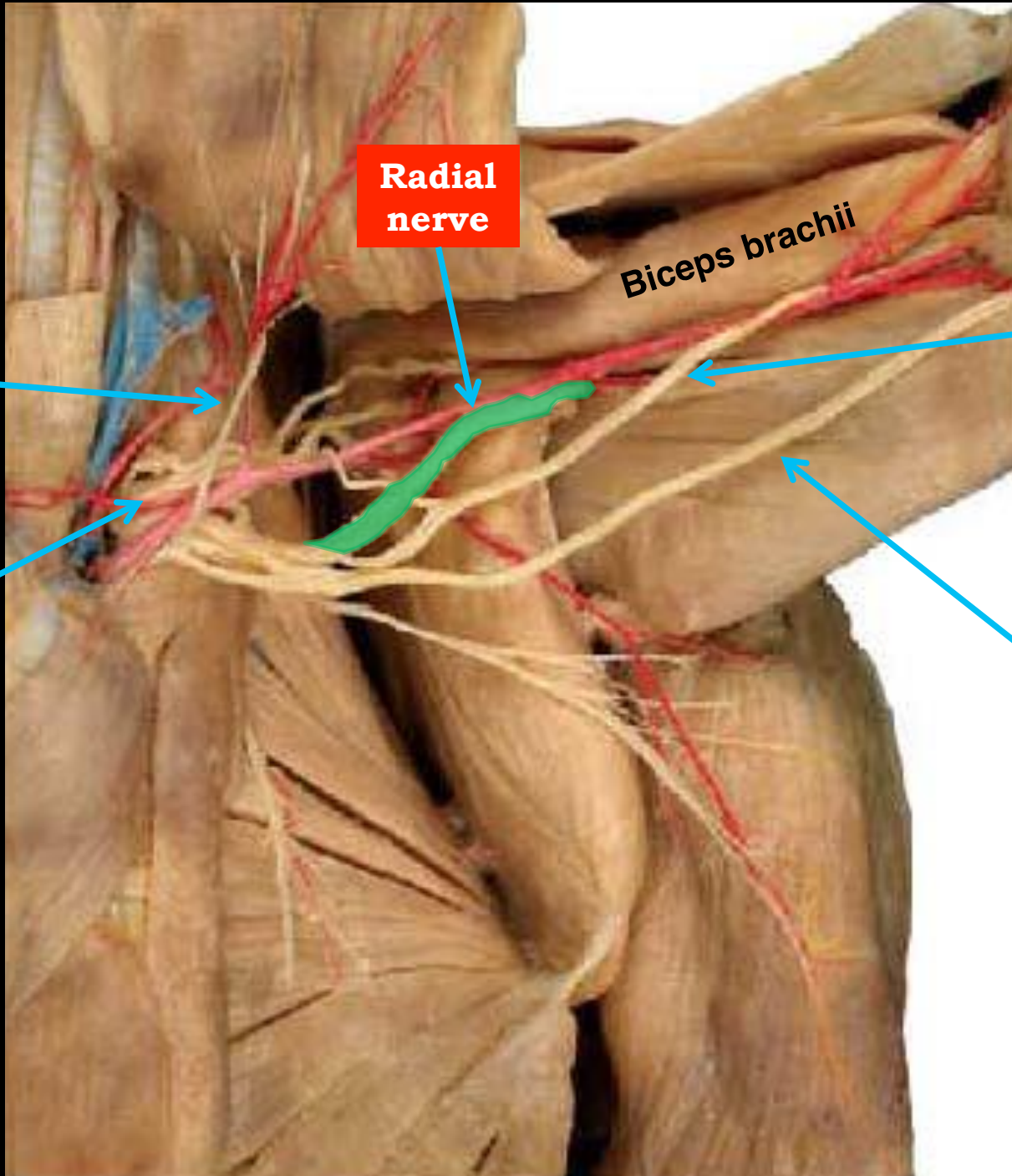



**Subscapular  
nerve**

**Axillary  
nerve**

**Radial  
nerve**

**Biceps brachii**

**CAT  
SPINAL  
NERVES  
Brachial  
Plexus**

**Median  
nerve**

**Ulnar  
nerve**





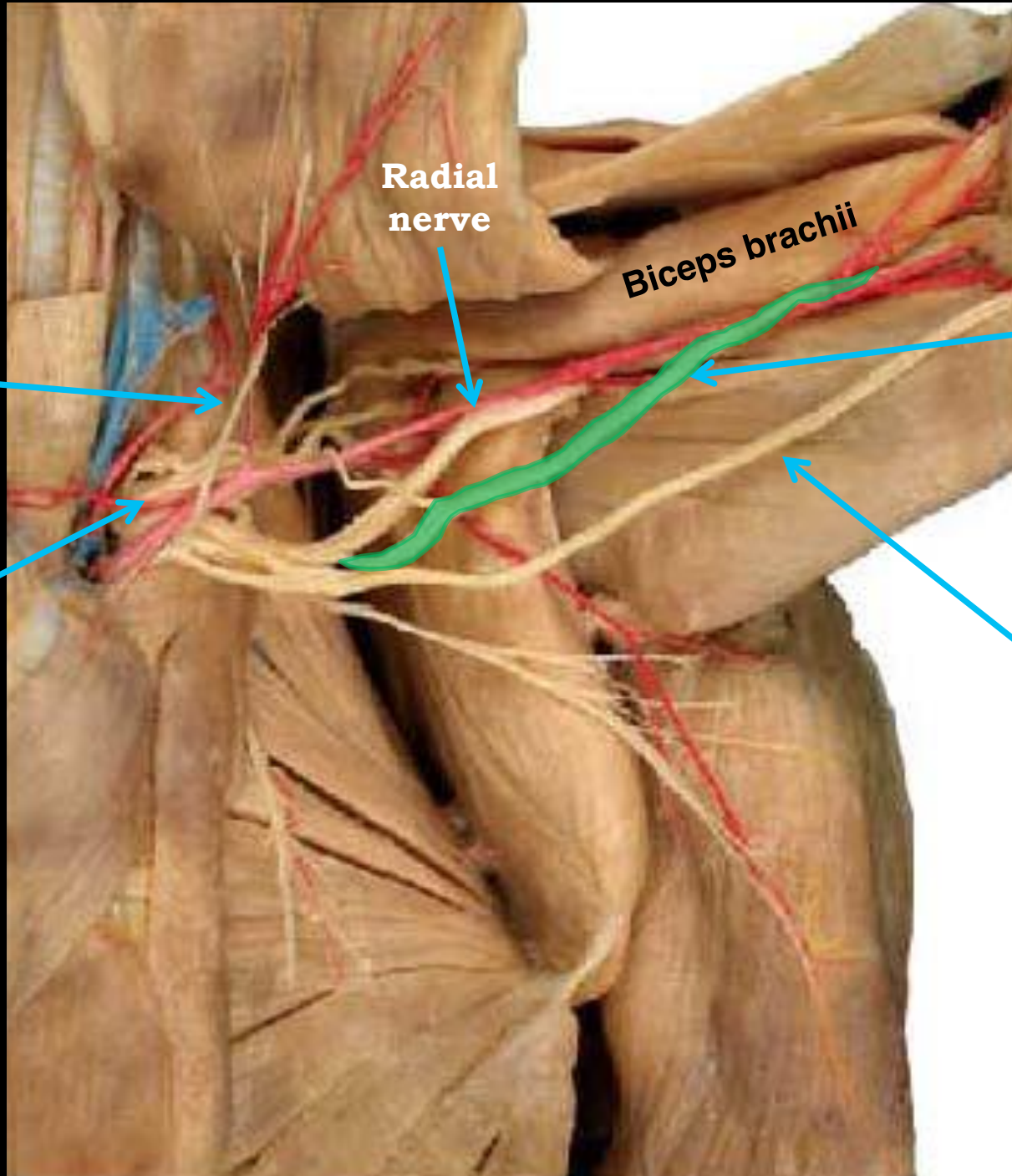



**CAT  
SPINAL  
NERVES  
Brachial  
Plexus**

**Subscapular  
nerve**

**Radial  
nerve**

**Biceps brachii**

**Median  
nerve**

**Axillary  
nerve**

**Ulnar  
nerve**



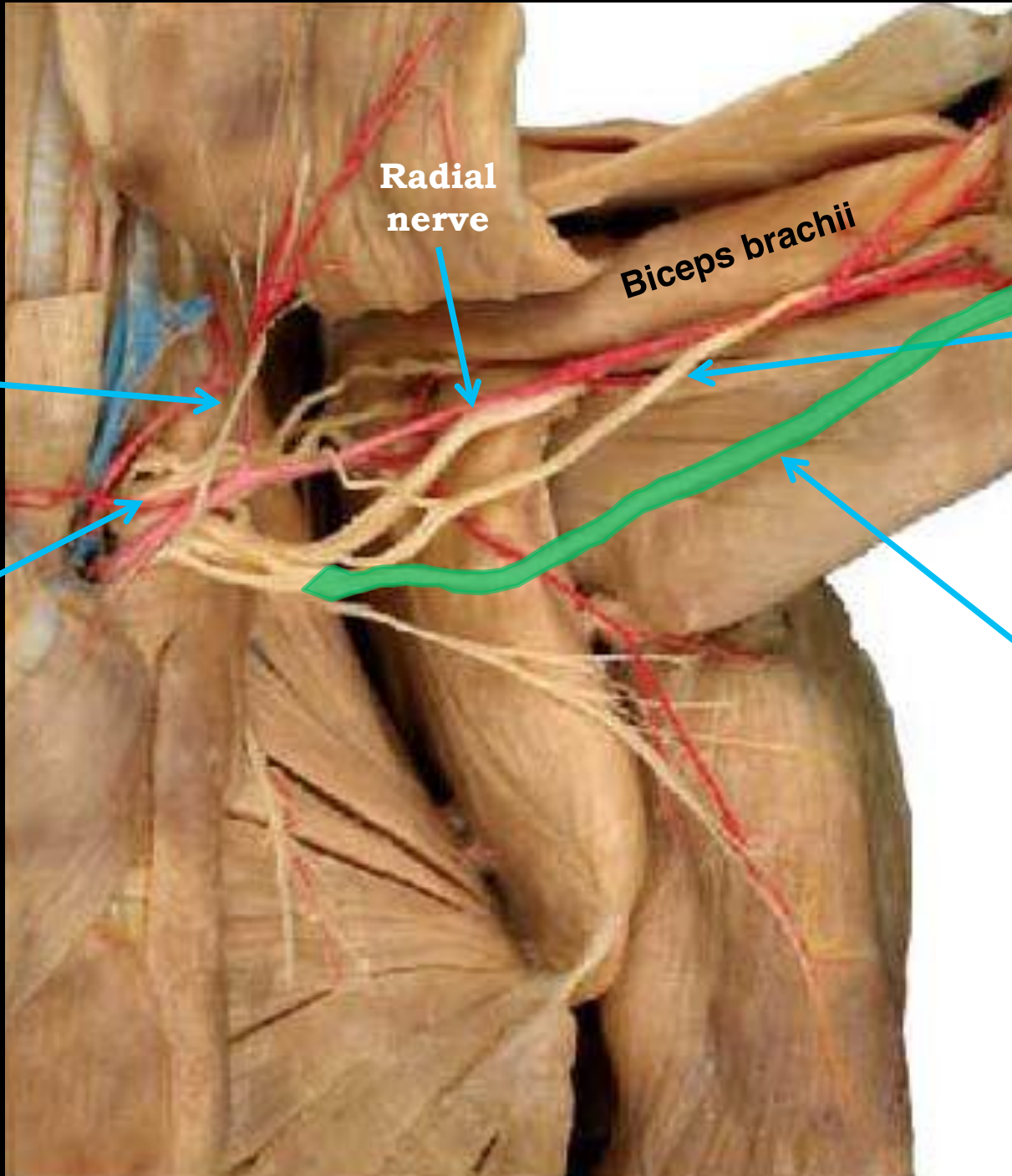

**CAT  
SPINAL  
NERVES  
Brachial  
Plexus**

**This is more what your  
cat will look like**







**CAT  
SPINAL  
NERVES  
Brachial  
Plexus**

**Subscapular  
nerve  
White**

**Radial  
Nerve  
Green**

**Median  
Nerve  
Yellow**

**Axillary  
nerve  
Pink**

**Ulnar  
Nerve  
Blue**



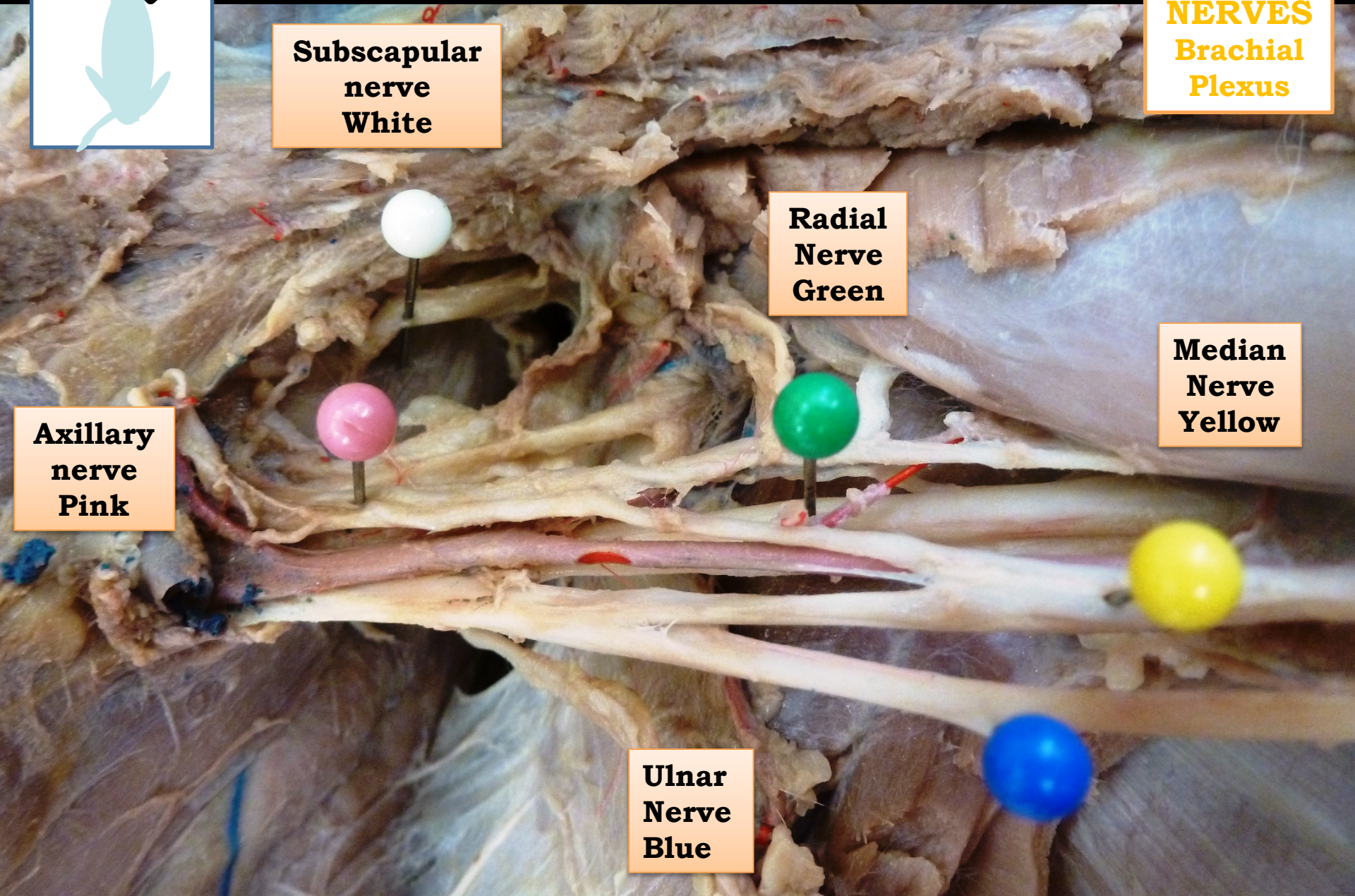

# CAT SPINAL NERVES

## Brachial Plexus

**Subscapular  
nerve  
White**



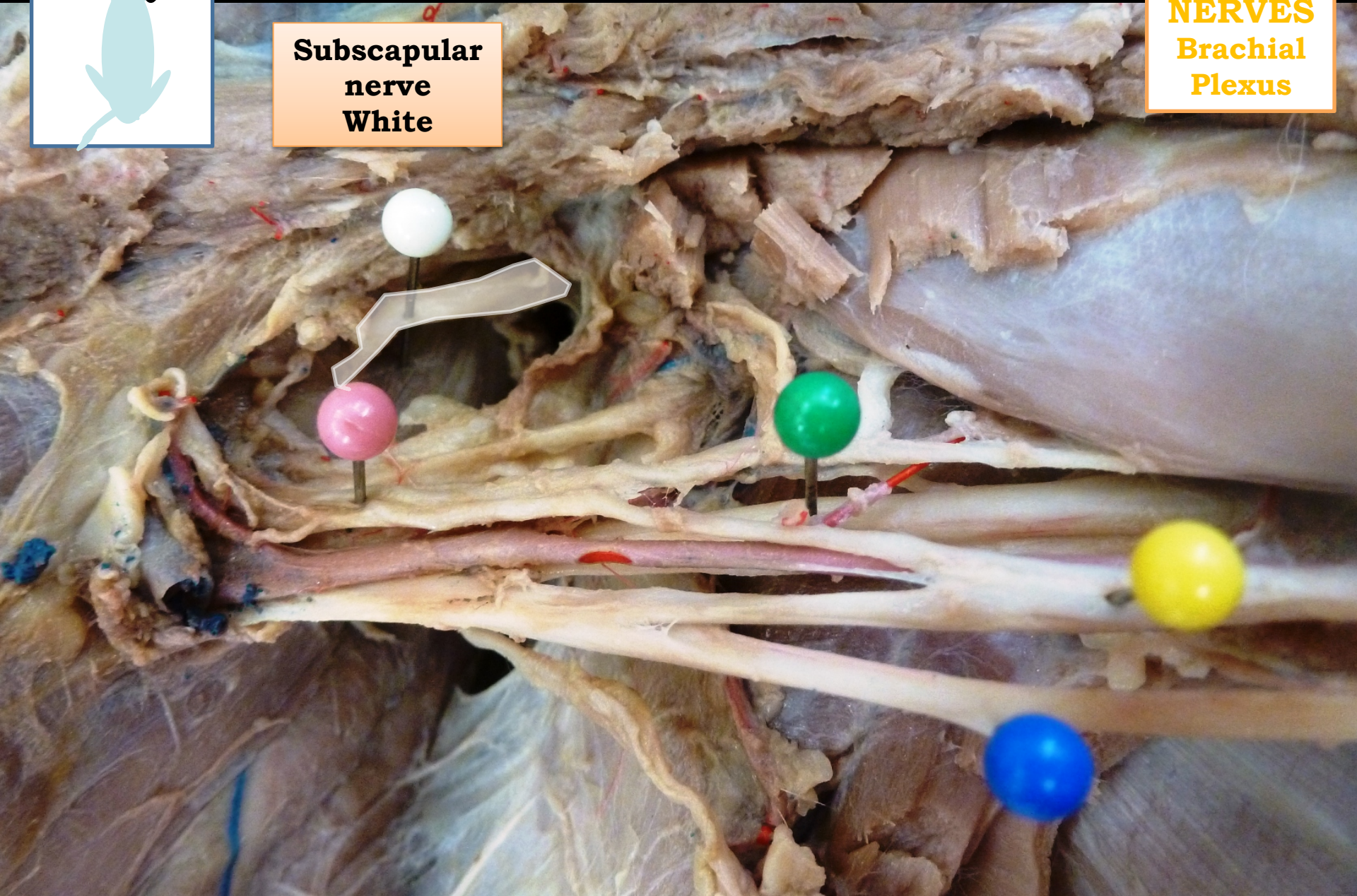



**CAT  
SPINAL  
NERVES  
Brachial  
Plexus**

**Subscapular  
nerve  
White**

**Axillary  
nerve  
Pink**





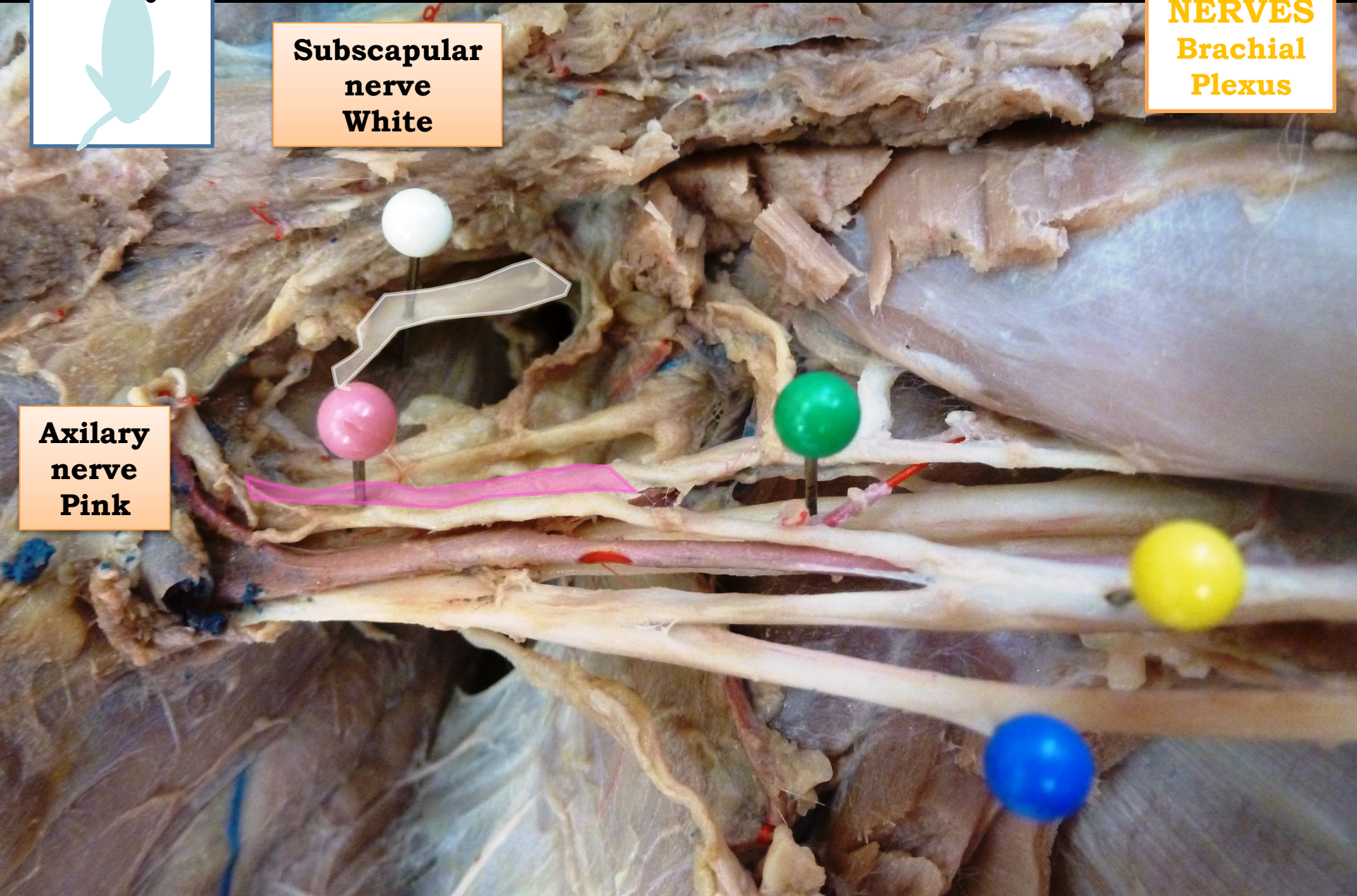

**CAT  
SPINAL  
NERVES  
Brachial  
Plexus**

**Subscapular  
nerve  
White**

**Radial  
Nerve  
Green**

**Axillary  
nerve  
Pink**







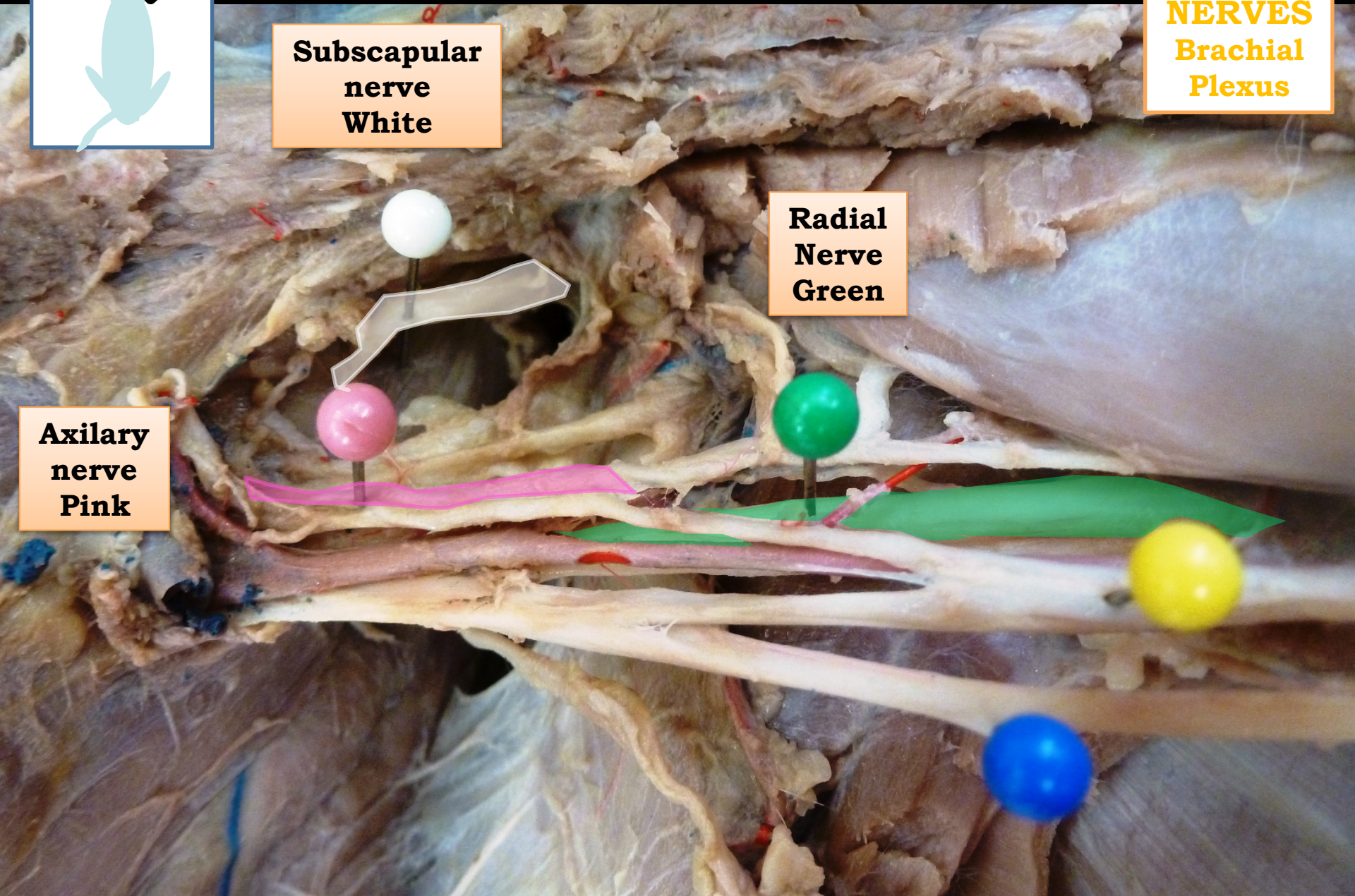



**CAT  
SPINAL  
NERVES  
Brachial  
Plexus**

**Subscapular  
nerve  
White**

**Radial  
Nerve  
Green**

**Median  
Nerve  
Yellow**

**Axillary  
nerve  
Pink**







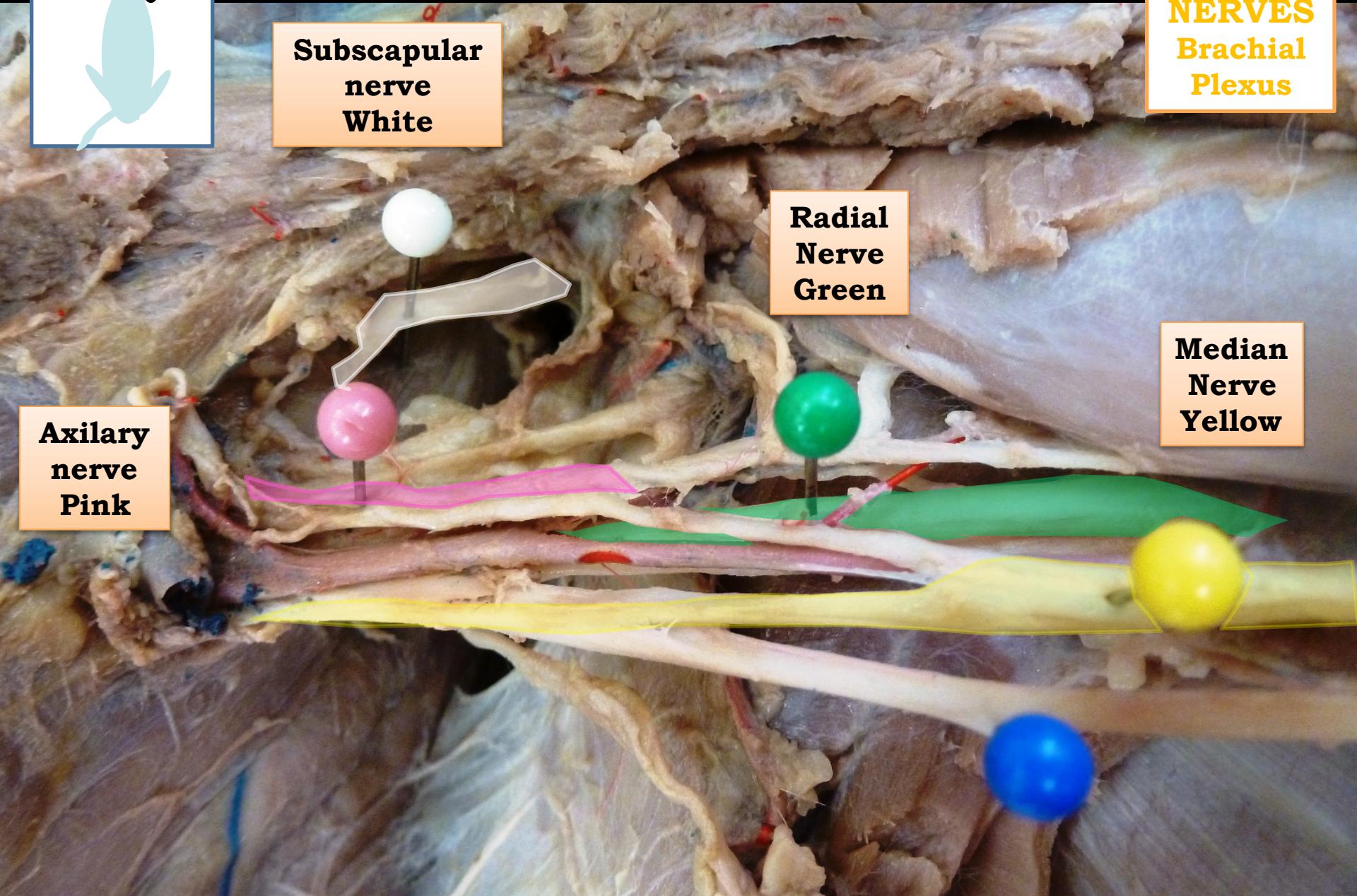



**CAT  
SPINAL  
NERVES  
Brachial  
Plexus**

**Subscapular  
nerve  
White**

**Radial  
Nerve  
Green**

**Median  
Nerve  
Yellow**

**Axillary  
nerve  
Pink**

**Ulnar  
Nerve  
Blue**

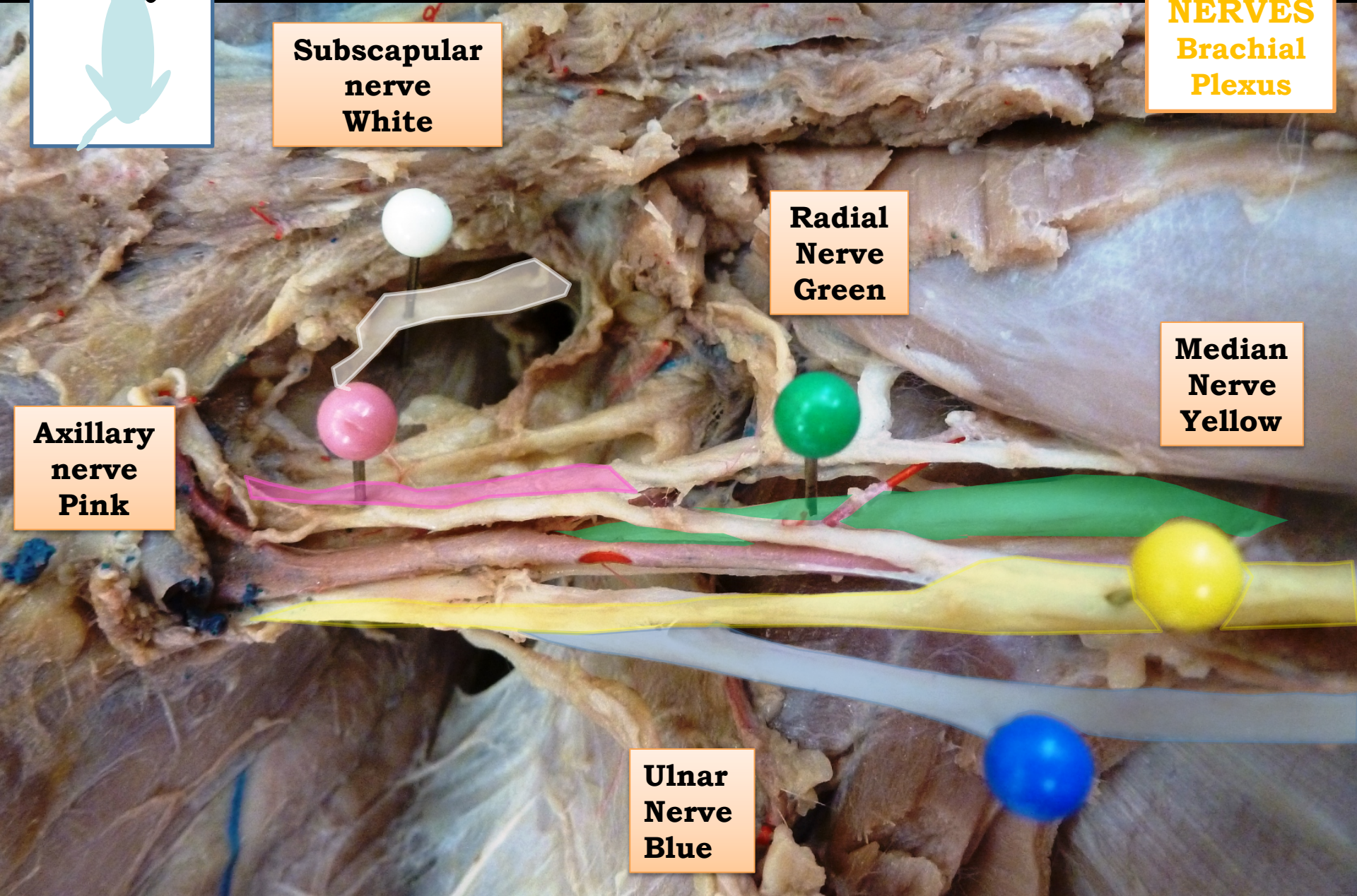



**CAT  
SPINAL  
NERVES  
Brachial  
Plexus**





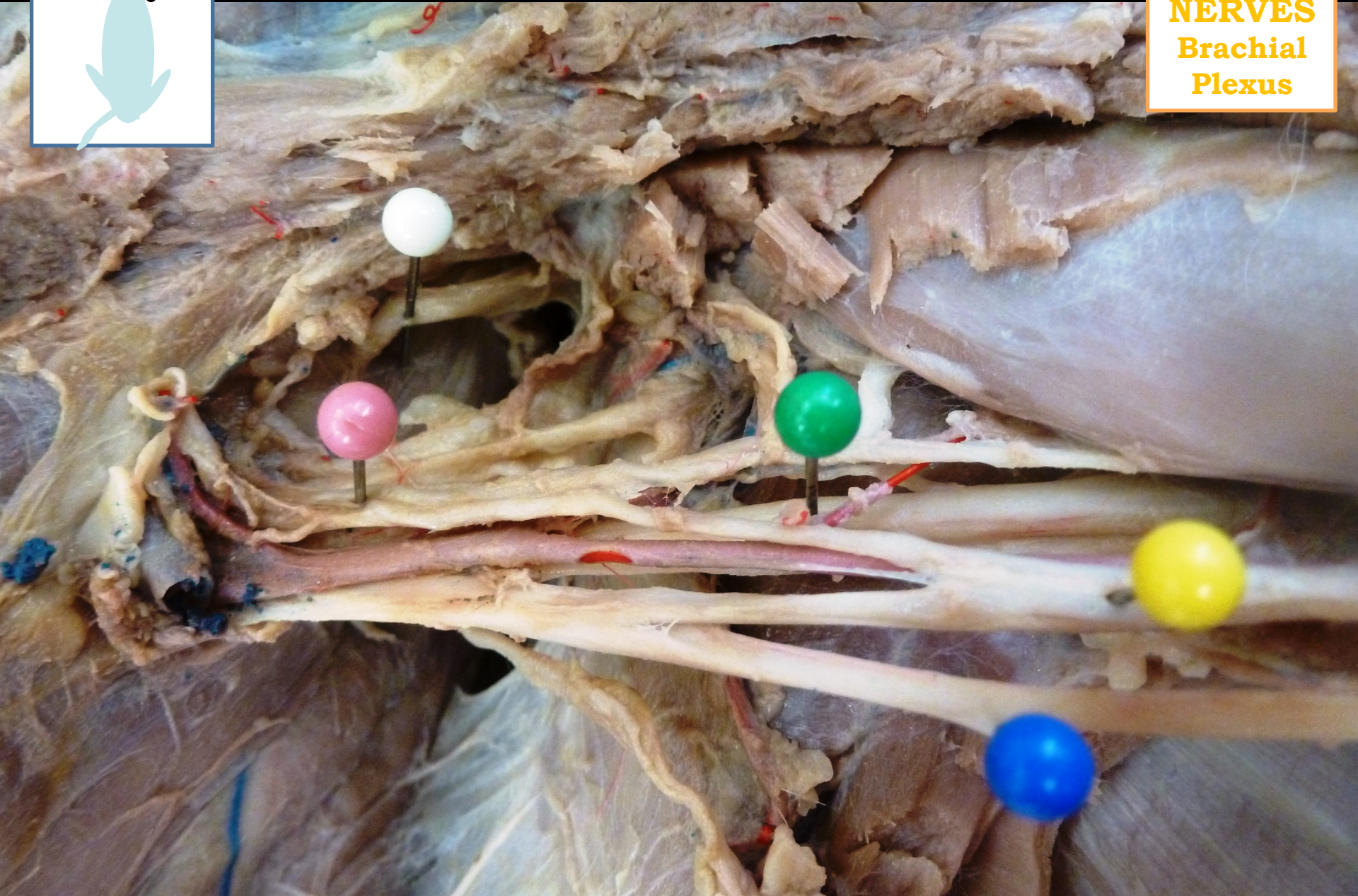

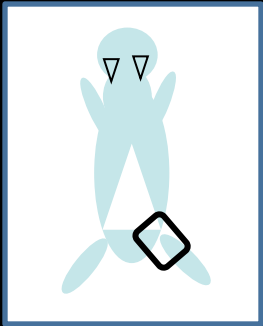

**CAT  
SPINAL  
NERVES  
Sacral  
plexus**



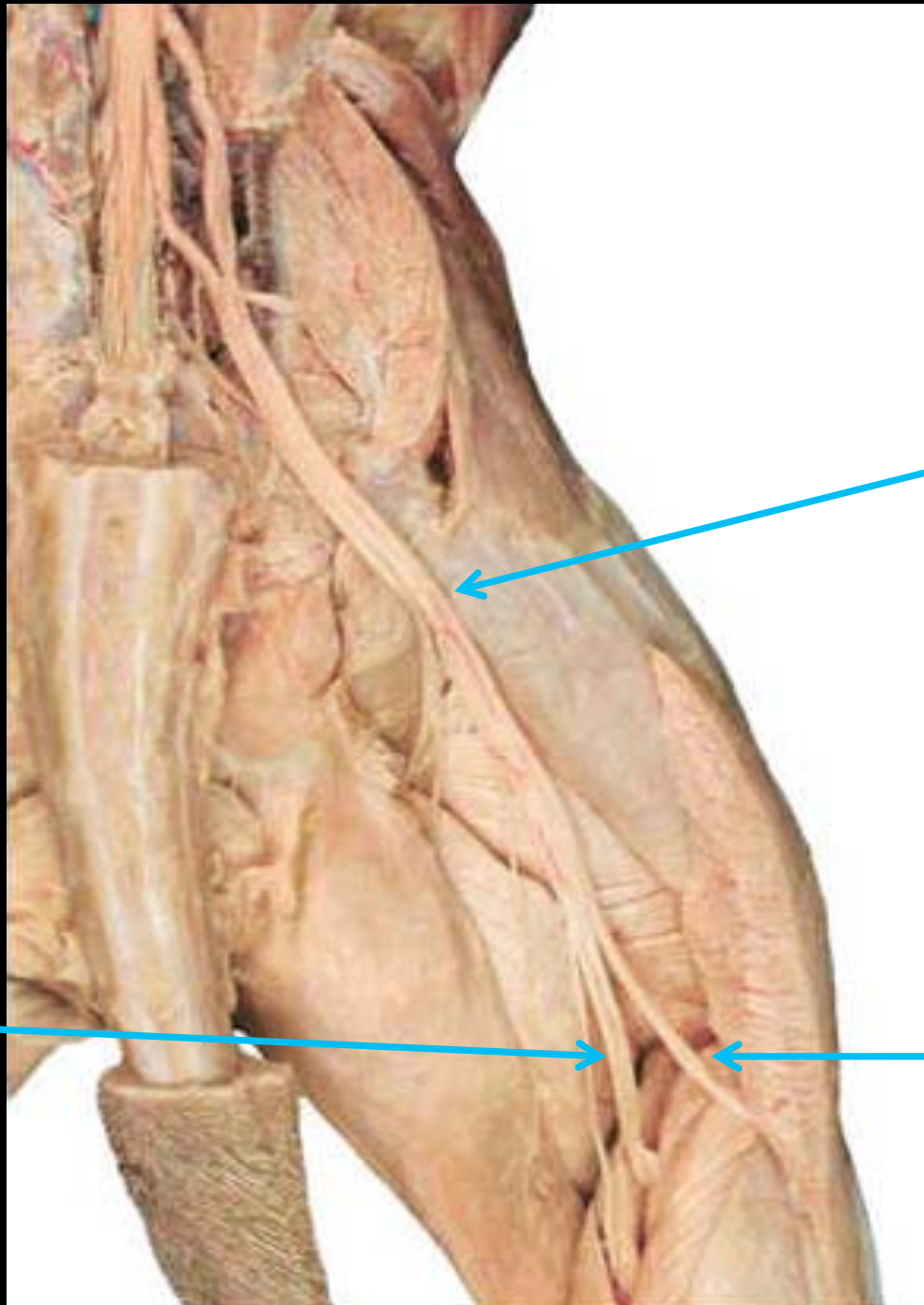

**Sciatic  
nerve**

**Tibial  
nerve**

**Common  
fibular  
nerve**



**Spine**

**Sciatic  
nerve  
Black**

**CAT  
SPINAL  
NERVES**

**Tail**

**Common  
Fibular  
(peroneal)  
nerve  
Light Green**

**Tibial  
nerve  
Red**

Note the side change on  
the cat from the previous  
slides. Don't learn it by  
left and right

**F  
o  
o  
t**





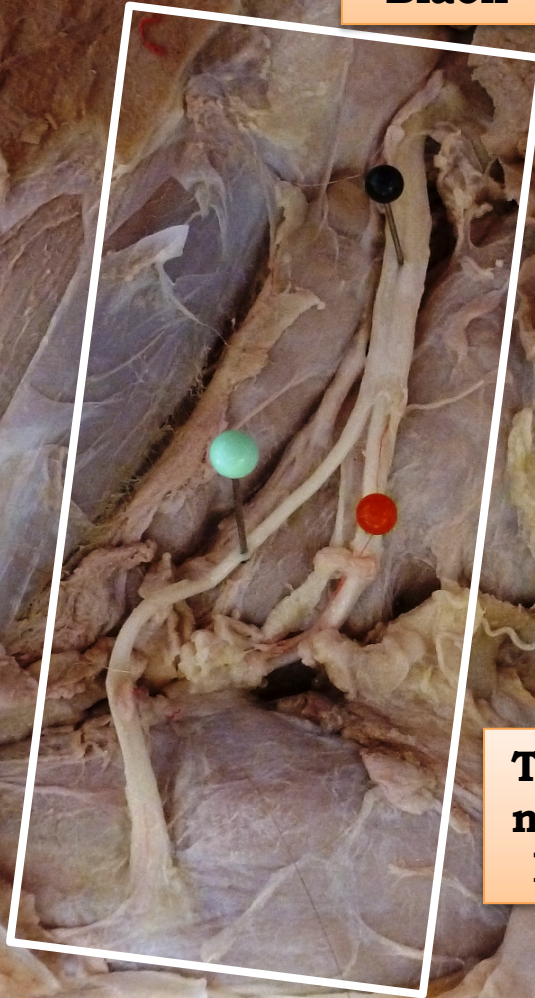

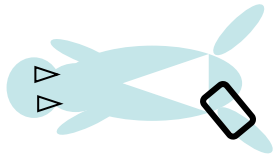

See that the Tibial nerve goes deep and the peroneal nerve goes to the outside of the leg and is thinner.



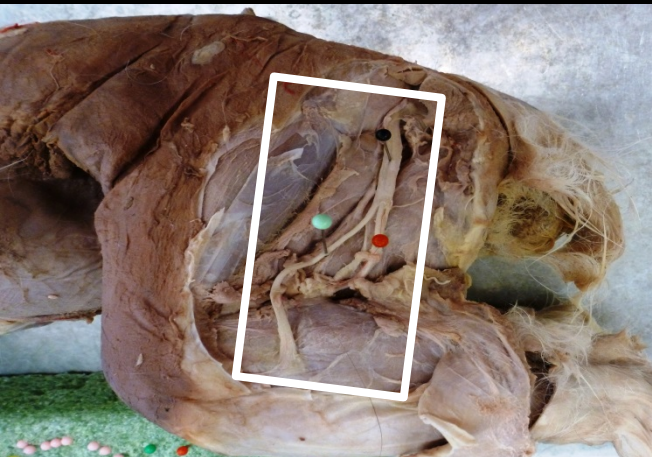

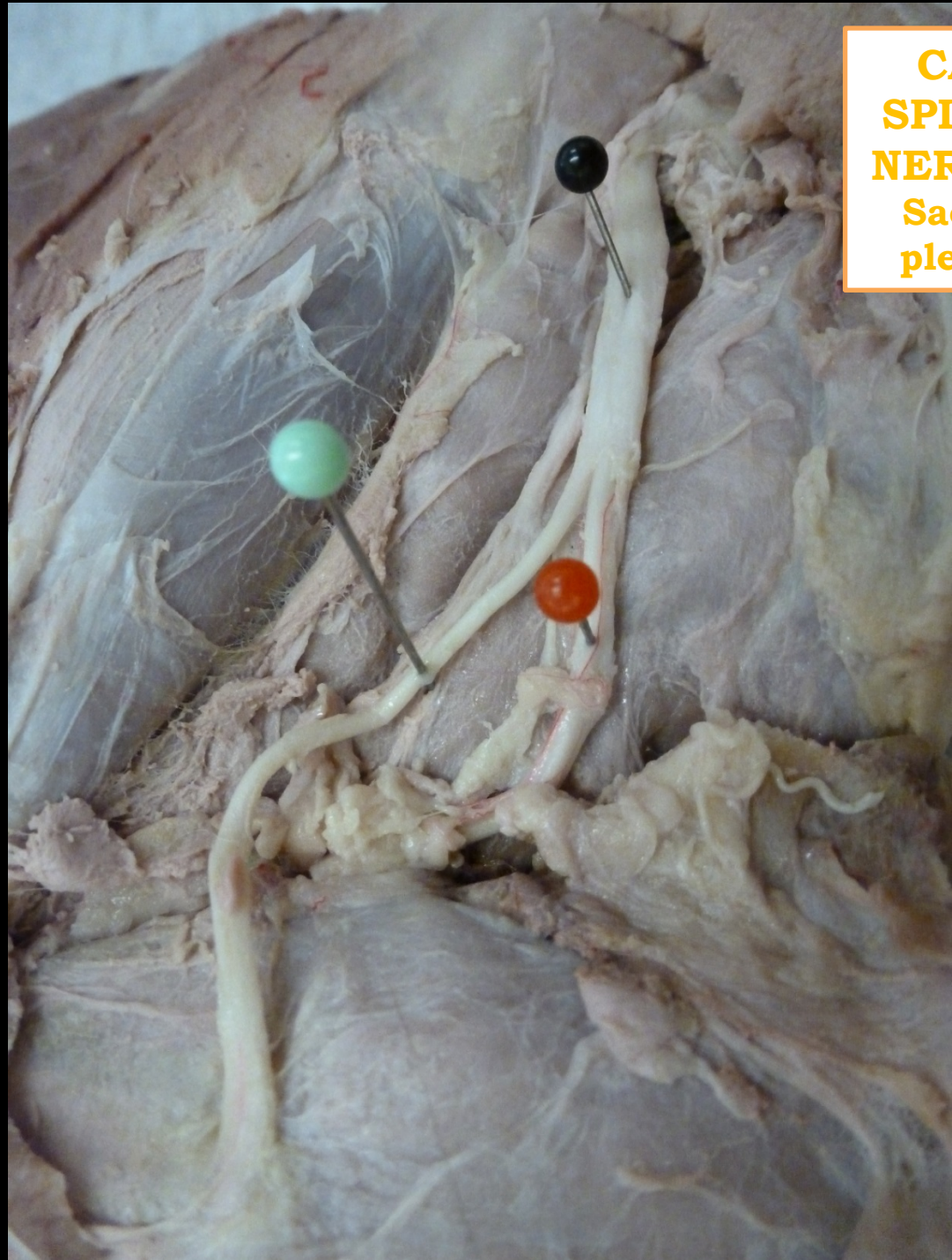

**CAT  
SPINAL  
NERVES  
Sacral  
plexus**

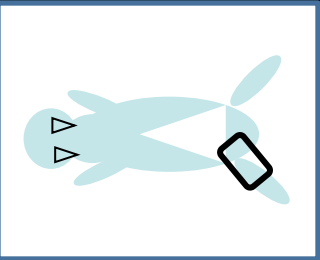

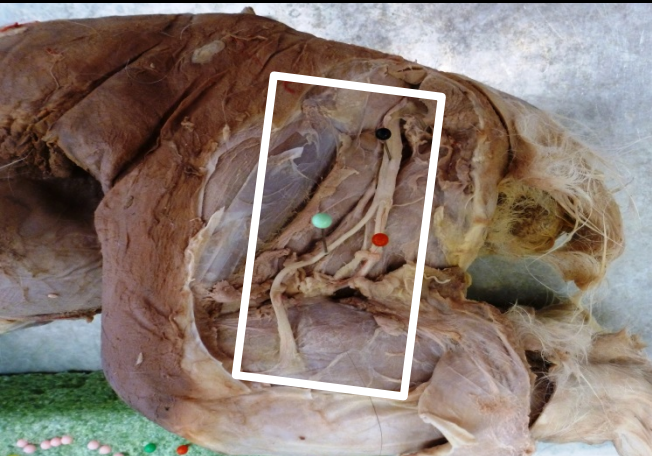

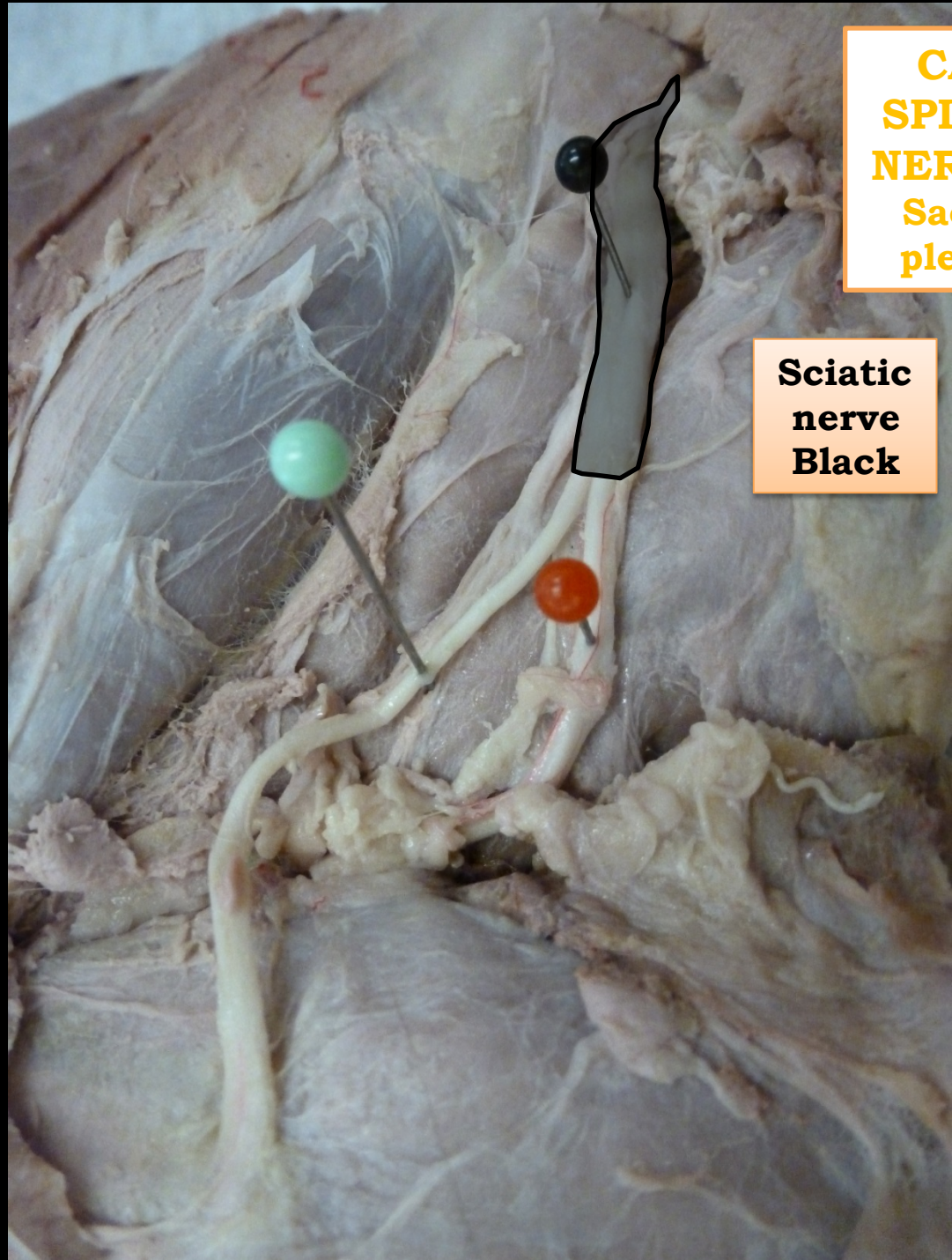

**CAT  
SPINAL  
NERVES  
Sacral  
plexus**

**Sciatic  
nerve  
Black**





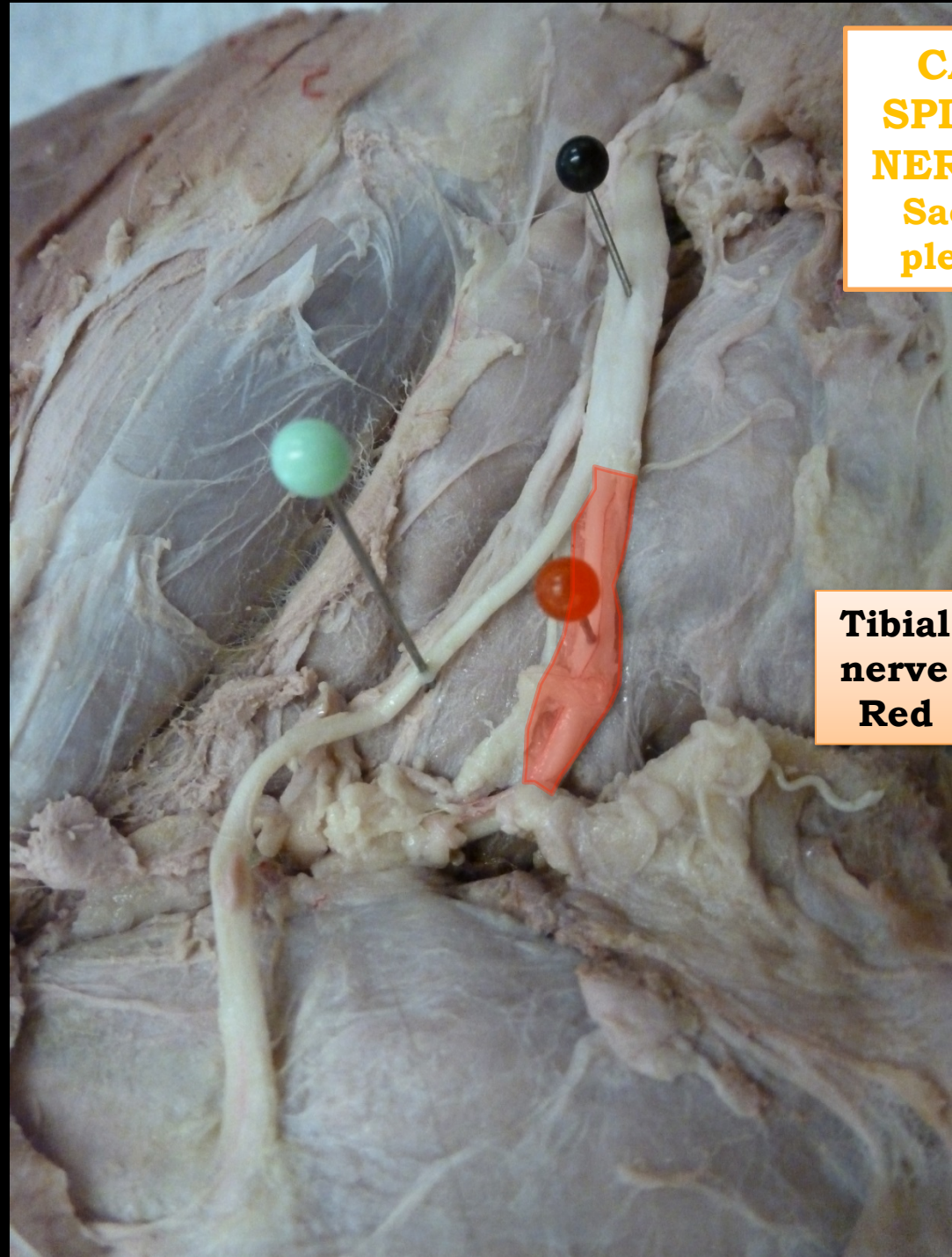

**CAT  
SPINAL  
NERVES  
Sacral  
plexus**

**Tibial  
nerve  
Red**





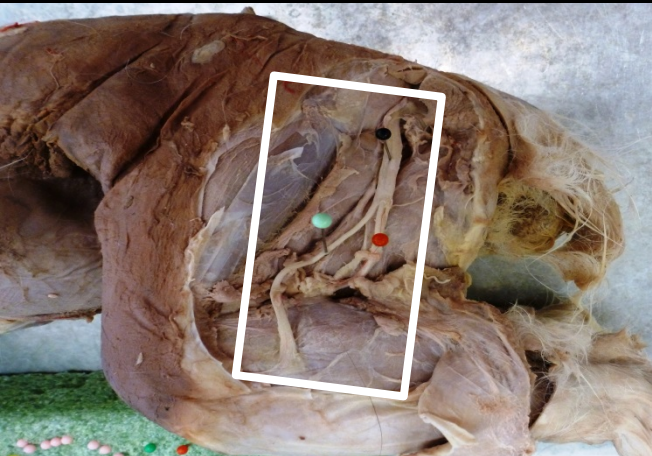



**Common  
Fibular  
(peroneal)  
nerve  
Light Green**

**CAT  
SPINAL  
NERVES  
Sacral  
plexus**







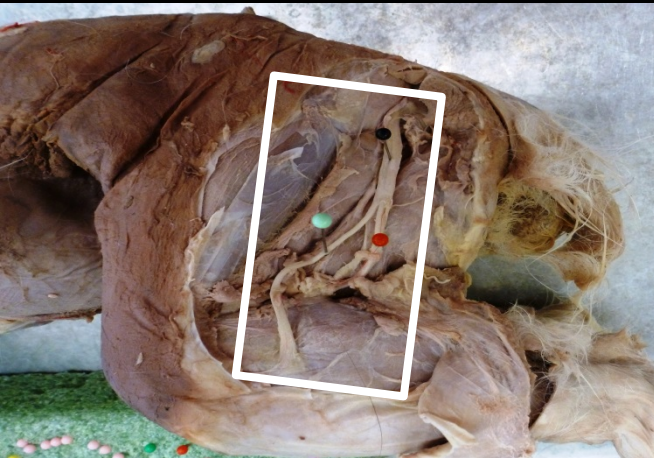

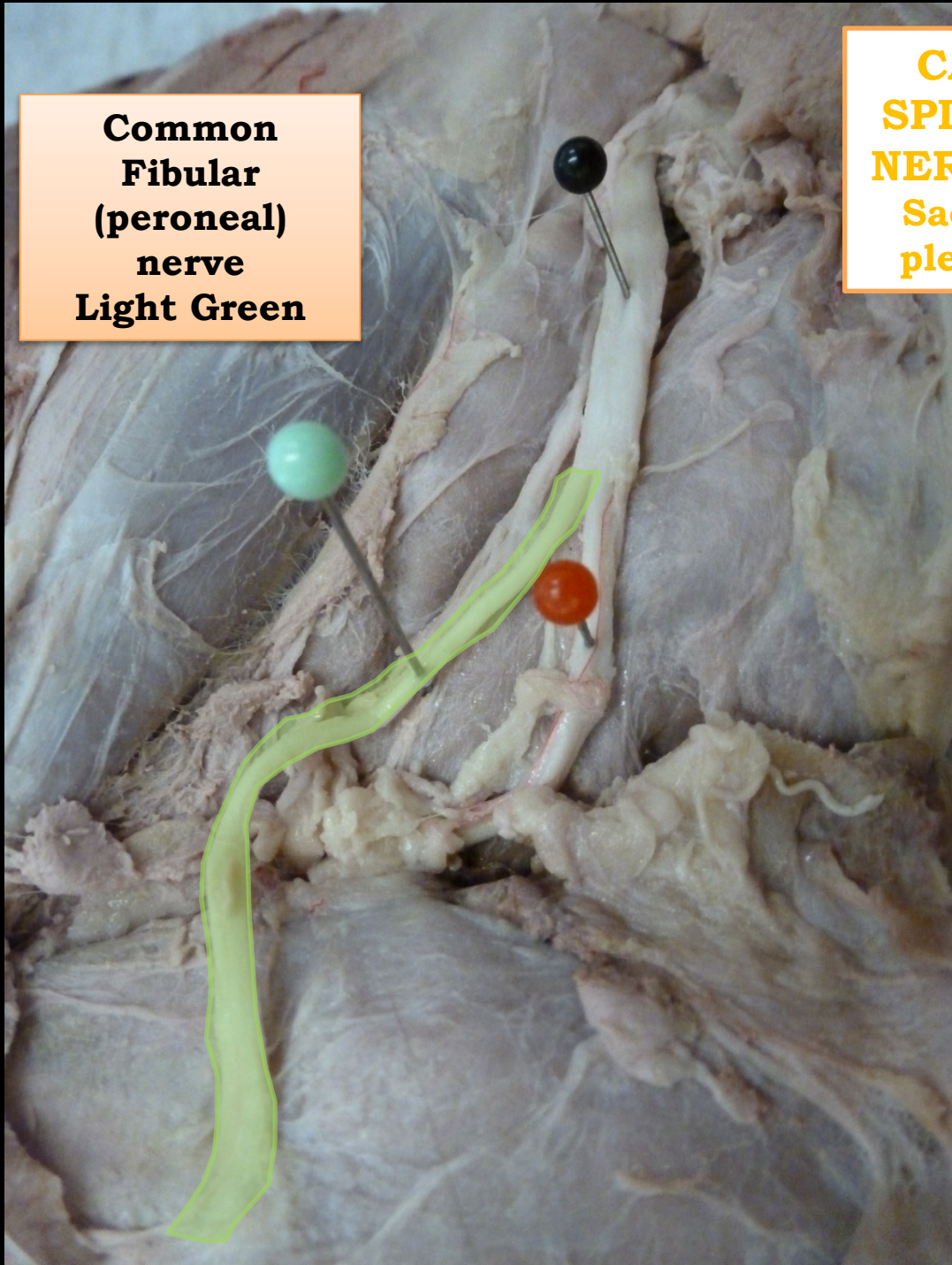



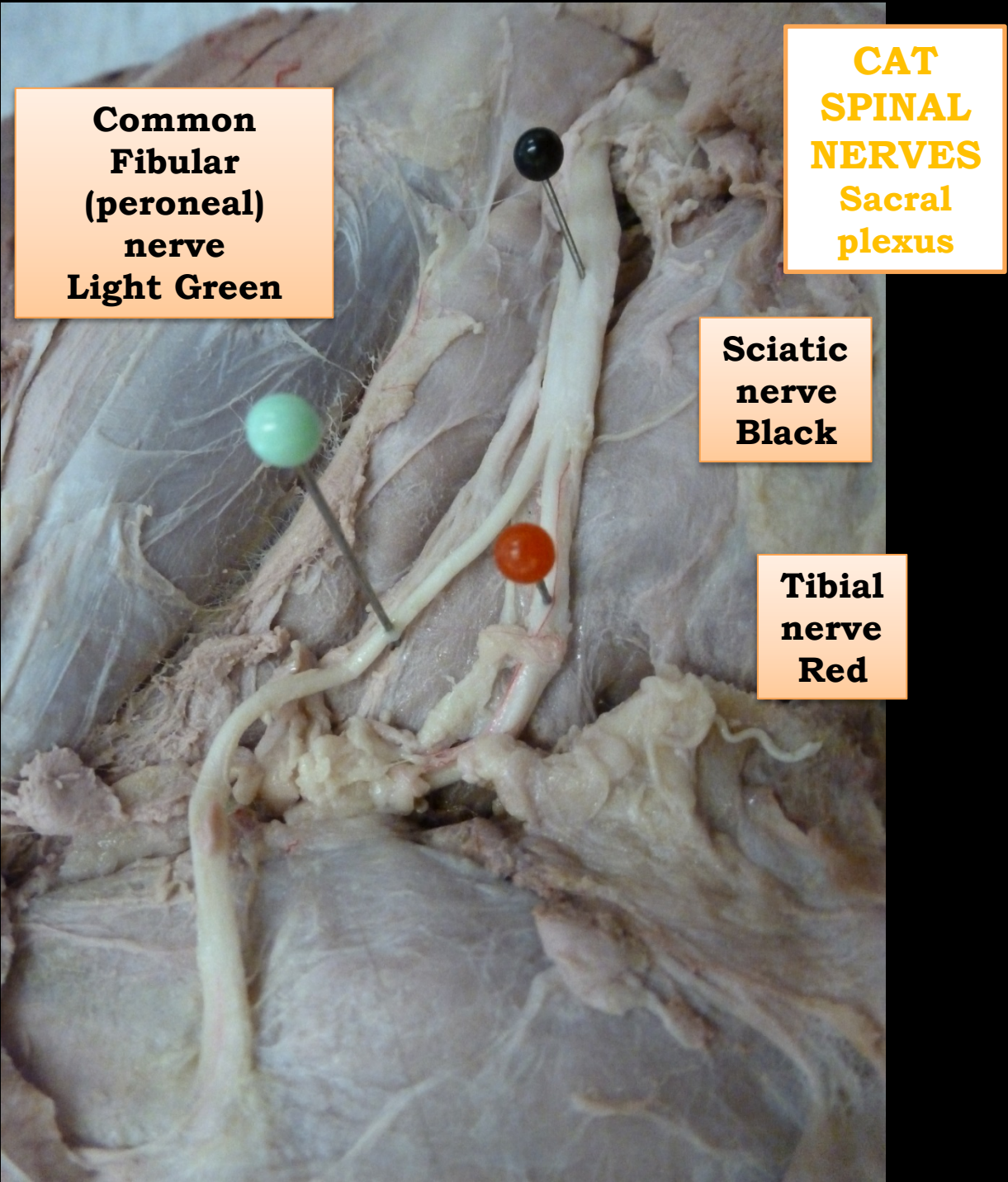

**Common  
Fibular  
(peroneal)  
nerve  
Light Green**

**CAT  
SPINAL  
NERVES  
Sacral  
plexus**

**Sciatic  
nerve  
Black**

**Tibial  
nerve  
Red**

